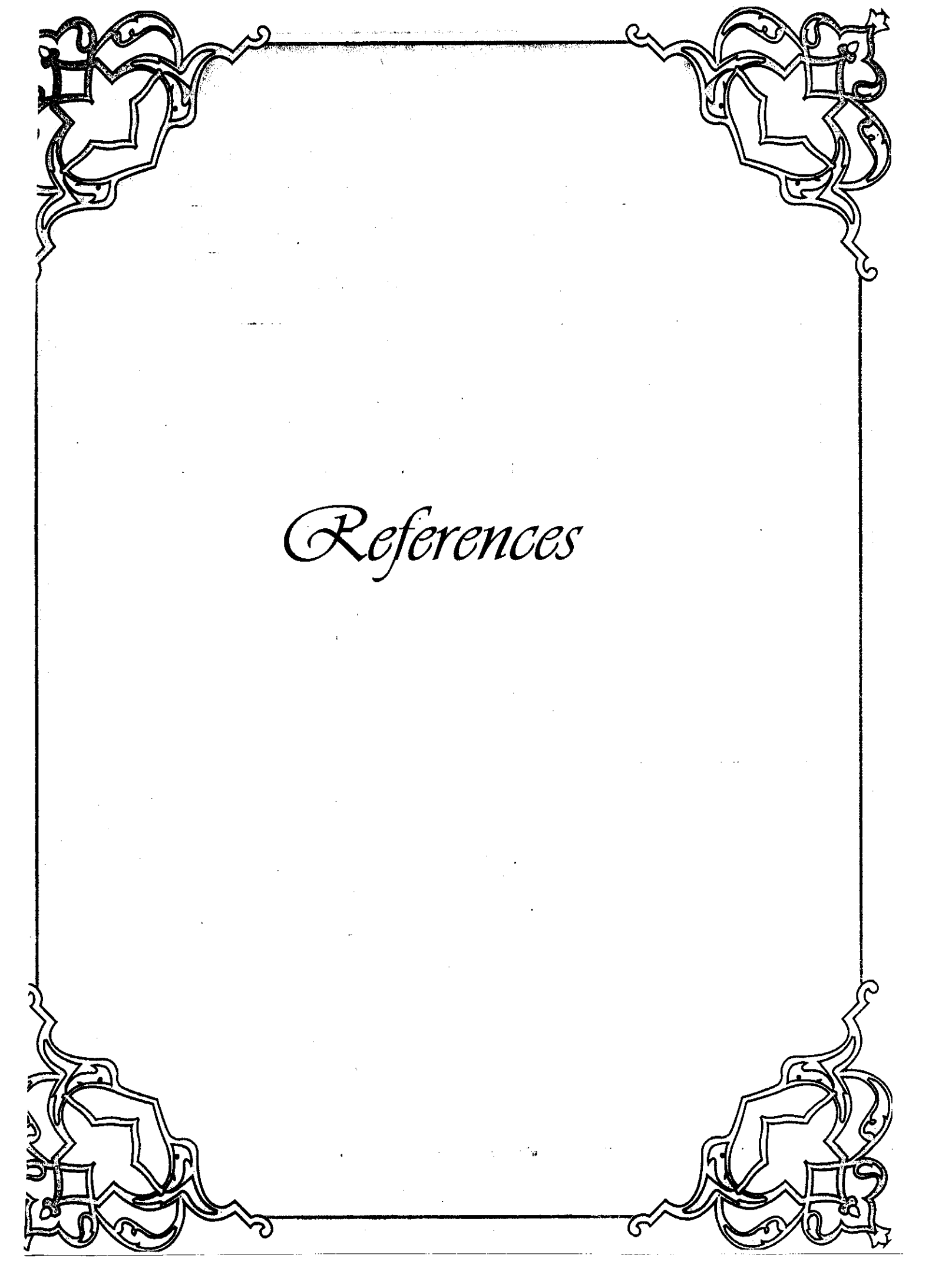




References

- **Aldridge MC, Sim A J W:** Colonoscopy findings in symptomatic patient without x-ray evidence of colonic neoplasms. *Lancet* 2: 833-834, 1986.
- **Acher S M and Semelka:** The gastrointestinal tract. In Higgins C B, Hricak H, and Helms C A: *Magnetic resonance imaging of the body*. Third edition. Lippincott-Raven. 27:677-700, 1997.
- **Angelelli G, Marcarini L, Lupo, et al:** rectal carcinoma: CT staging with water as contrast medium. *Radiology* 169 (177: 511: 513, 1990.
- **Balthazar E J, Megibow A J, Hulnick D:**
Carcinoma of the colon: Detection and preoperative staging by CT. *AJR Am J Roentgenol* 150:301-306, 1988.
- **Bartram C I and Thornton A :** Colonic polyp patterns in familial polyposis. *AJR Am J Roentgenol* 142:305-308, 1984.
- **Barry JM, Mulley A G, Richter J M:** Effect of workup strategy on the cost-effectiveness of fecal occult blood screening for colorectal cancer. *Gastro-*

enterology 93: 301-310, 1987.

- *Beahrs O H, Sanfelippo P M*: Factors in prognosis of colon and rectal cancer. *Cancer* 28:213-218, 1971.
- *Brodney J T and Cohen A M*: Peritoneal seeding following potentially curative resection of colonic carcinoma Implications for adjuvant therapy. 34: 723- 727, 1991.
- *Buhler H, Seefeld U, and Deyhle P*: Endoscopic follow up after colorectal cancer surgery: Early detection of local recurrence. *Cancer* 54: 791-793, 1984.
- *Butch R J, Wittenberg J, Mueller P R*: Presacral masses after abdomino-perineal resection for colo-rectal carcinoma: The need for needle biopsy. *AJR Am J Roentgenol* 144:309-312, 1985
- *Butch R J, Stark D D, Wittenberg J, Tepper J E, Saini S, Simeone J F, Mueller P R, and Ferrucci J T*: Staging rectal cancer by MR and CT. *AJR* 146: 1155-1160, 1986.

- *Chan TW, Kressel HY, Milestone B, Tomachefski J, Schnall M, Roseta E, and Daly J:* Rectal carcinoma: Staging at MR imaging with endorectal surface coil. Work in progress. Radiology 181:461-467, 1991.
- *Chapman S and Nakielny R:* Abdomen and gastrointestinal tract. In Chapman S and Nakielny R. Aid to radiological differential diagnosis. Third edition. WB Saunders. 6:241-243, 1995.
- *Chapuis P H, Fisher R, Dent O F:* The relationship between different staging Methods and survival in colorectal carcinoma. Dis Colon Rectum 28:158-161, 1985
- *Chen Y M, Ott D J Wolfman N T et al.* Recurrent colorectal carcinoma: evaluation with barium enema examination and CT. Radiology 163:307-310, 1987.
- *Cho K C, Gold S M:* Computed tomography of Krukenberg,s tumors. AJR Am J Roentgenol 145:285-288, 1985

- *Cohen A M, Minsky B D, and Schilsky R L:* Colon cancer. In DeVita V T, Hellman S, Rosenberg S A: Cancer: principles and practice of oncology. J.B Lippincott company. Fourth edition 30: 929-977, 1993.

- *Cohen A M, Minsky B D, and Friedman M A:* Rectal cancer. In DeVita V T, Hellman S, Rosenberg S A: Cancer: principles and practice of oncology. J.B Lippincott company. Fourth edition 31: 978-1005, 1993.

- *Collier B D, Abdel-Nabi H, Doerr R J, Harwood S, Olson J, Kaplan E, Winzelberg G G, Grossman S J, Krag D N, and Mitchell E P:* Immunoscintigraphy performed with In-111-labeled CYA-103 in management of colorectal cancer: Comparison with CT. Radiology 185: 179-186, 1992.

- *Corman J, Arnoux R, Peloquin A:* Blood transfusion and survival after colectomy for colorectal cancer. Cancer 58: 1340-1345, 1986.

- *de Lange E E, Fechner R E, Wanebo H J*: Suspected recurrent rectosigmoid carcinoma after abdomino-perineal resection: MR imaging and histopathologic findings. *Radiology* 170:323-328, 1989.
- *DeMello J, Struthers L, Turner r et al*: multivariate analysis as aides to diagnosis and assessment of prognosis of gastro-intestinal cancer. *Cancer* 51: 1120-1231, 1983
- *Dodd G D, Dodds W J, Mahieum P G, Margulis A R, Schnyder P, Stewart E, and Thoeni R F, Colon*. In Margulis A R, Burhenne H J. *Practical alimentary tract radiology*. Mosby-Year Book. 8: 221- 291, 1993.
- *Dubbins P A*: The small bowel and colon. In Costgrove D, Meire H and Dewbury K (eds): *Abdominal And General Ultrasound*. Churchill livingstone.; 44: 765-776 1993.
- *Eisenberg R L*: Narrowing of the colon. In Eisenberg R L (editor): *Gastrointestinal radiology: A pattern approach*. second edition J.B. Lippincott. 49: 622-634, 1990

- **Feczko P J, Halpert Rd:** Reassessing the role of radiology in hemoccult screening, AJR. 146: 697-701, 1996.
- **Feczko P J, Collins D and Mezwa D G.** Metastatic disease involving the gastrointestinal tract. Radiologic Clinics of North America; 31:1359-1373, 1993.
- **Ferrucci J T:** Screening for colon cancer: Controversies and recommendations. Radiologic Clinics of North America 31: 1189-1195, 1993.
- **Freedman L.S, Macskill P, Smith A N:** Multivariate analysis of prognostic factors for operable rectal cancers. Lancet 2: 733-736, 1984
- **Freeny P C, Marks W M N, Ryan J A, Bolen J W.** Colorectal carcinoma, evaluation with CT: Pre-operative staging with and detection of postoperative recurrence. Radiology 158:347-353,1986.
- **Gelfand D W:** Gastrointestinal radiology. A short history and predictions for the future. AJR 150:727-730, 1988.

- *Gelfand D W*: Colorectal cancer: Screening strategies. Radiologic Clinics of North America 35: 431:438, 1997.
- *Gelfand D W and Ott D J*: Single versus double contrast gastro-intestinal studies: Critical analysis of reported statistics. AJR,137: 523-528, 1981.
- *Gelfand D W and Ott D J*: The economics implications of radiologic screening for colonic cancer. AJR,156: 939-943, 1991.
- *Glick S, Wagner J and Johnson C D*: Cost- effectiveness of double contrast barium enema in screening of colorectal cancer. AJR,170: 629-636, 1998.
- *Goldberg S M, Nivatvongs S, Rothenberger D A*. Colon, Rectum and Anus. In Schwartz S, Shires G T, Spencer F C, and Husser W C. Principles of surgery. Fifth edition. McGraw-Hill company 28: 1225:1234, 1989.
- *Goligher J, Duthie H and Nixon H*: Incidence and pathology of carcinoma of the colon and rectum. In Goligher J, Duthie H and Nixon H (eds) Bailliere Tindall London, fifth edition 5:425-464, 1984.

- **Gore R M:** Colorectal cancer: Clinical and pathologic features. Radiologic Clinics of North America 35: 403:430, 1997.
- **Given A.D.T, McFarland P.S and Colander R.** Tumors of the large intestine. In Given A.D.T, McFarland P.S and Colander (eds): Pathology Illustrated. Fourth edition Churchill Livingstone. 409: 413, 1994.
- **Grabbe E, Winkler R:** Local recurrence after sphincter-saving resection for rectal and rectosigmoid carcinoma. Value of various diagnostic methods. Radiology 155: 305-310, 1985.
- **Griffin M R, Bergstrahl E J, Coffey RJ, et al:** Predictors of survival after curative resection of carcinoma of the colon and rectum. Cancer 60:2318-2234, 1987.
- **Hagga J R and Alfidi R J.** Computed tomography of the abdomen. P212-220. Mosby.
- **Haskell C.M, Lavey R S and Ramming K P:** colon and rectum In Neoplasms of the gastrointestinal system 40: 469-477.
- **Harvey C J, Amin Z, Hare C M B, Gillams A R, Novelli M R Boulos P B, and Lees W R:** Helical CT pneumocolon to assess colonic tumors: Radiologic pathologic correlation.

AJR: 170: 1439-1443, 1998.

- **Heiken J P, Weyman P J, Lee J K, Balfe D M, Picus D, Brunt E M, Flye M W:** Detection of focal hepatic masses: prospective evaluation with CT, Delayed CT, Ct during arterial portography and MRI imaging. Radiology 171: 47-51 1989.
- **Husband JE, Hodson NJ, Parsons CA:** The use of computed tomography in recurrent rectal tumors. Radiology 134: 677-682, 1980.
- **Hussain S M, Outwater E K, and Siegelman E S:** Mucinous versus non-mucinous rectal carcinomas: Differentiation with MR imaging. Radiology 213: 79-85, 1999.
- **Jeffrey R B and McGahan J P:** gastrointestinal tract and peritoneal cavity. In McGahan J P and Goldberg B B (eds). Diagnostic ultrasound: A logical approach. Lippincott-Raven, Philadelphia. 19 : 511: 536, 1998.
- **Johnson DA, Gurney MS, Volpe RJ, et al:** A prospective study of the prevalence of colonic neoplasms in asymptomatic patients with an age-related risk. Amr. Gastroenterol 85:969-974, 1990

- ***Kadell B M, Zimmerman P, Lu D:*** Radiology of the abdomen.
In Zinner M J, Schwartz S I, Ellis H, Ashley S W, McFadden D W (eds): *Magnott's abdominal operations*. Prentice Hall International ,Inc. Tenth edition. 1: 3- 111, 1997.
- ***Kelvin F M, Gardiner R, Vas W, and Stevenson G W:***
Colorectal carcinoma missed on double contrast barium enema study: A problem in perception. *AJR* 137: 307-313, 1981
- ***Kelvin F M, Korobkin M, Heaston D K, Grant J P and Akwari O.*** the pelvis after surgery for rectal carcinoma: Serial CT observation with emphasis on non-neoplastic features. *AJR* 141: 959-964, 1983.
- ***Kelvin F M and Maglinte D T:*** Colorectal carcinoma: A radiologic and clinical review. *Radiology* 164:1-8, 1987
- ***Koehler R E, Memel D S, Stanley R J.*** Gastrointestinal tract. In Lee J C T, Sagel S S, Stanley R, Heiken J P (eds). *Computed body tomography with MRI correlation*. Third edition Lippincott-Raven. 11:637-700, 1998.

- *Krestin G P, Steinbrich W, Friedmann G:* Recurrent rectal cancer: Diagnosis with MR imaging versus CT. Radiology 168: 307-311, 1988.
- *Lee J K T, Stanley R J, Sagel S S, et al:* CT appearance of the pelvis after abdominoperineal resection for rectal carcinoma. Radiology 141:737-741.1981.
- *Lee J K T and Bartman 1990*
- *Mainar A, Tejero E, Maynar M, Ferral H, and Castaneda-Zuniga W:* Colorectal obstruction: Treatment with metallic stents. Radiology 198:761-764, 1996
- *Margulis A R, and Thoeni R F:* The present status of radiologic examination of the colon. Radiology 167: 1-5, 1988.
- *Mascagni D, Corbellini L, Uricuoli P, et al:* Endoluminal ultrasound for early detection of local recurrence of rectal cancer. Br J Surg76: 1176-1180, 1989.

- **Maxwell-Armstrong C, Durrant L, Scholefield J.** Immune treatment of colorectal carcinoma. In Johnson C D and Taylor L (eds). Recent advances in surgery. Churchill Livingstone (1999) 21: 97-112.
- **McCarthy S M, Barnes D, Deveney K, Moss A A, and Goldberg H:** Detection of recurrent rectosigmoid carcinoma: Prospective evaluation of CT and clinical factors. AJR Am J Roentgenol 144:577-579, 1985.
- **McDaniel K P, Charnangavej C, DuBrow R A:** Pathways of nodal metastasis in Carcinomas of the cecum, ascending colon and transverse colon: CT demonstration. AJR Am J Roentgenol 161:61-65, 1993
- **Megibow A J.** The gastrointestinal tract. In Haaga J R, Lanzieri C F, Sartoris D J, and Zerhouni E.A (eds) Computed tomography and magnetic resonance imaging of the whole body, Mosby, third edition. 28: 855-895, 1994.

- **Midgley R S and Kerr J.** Adjuvant chemotherapy for colorectal cancer. In Johnson C D and Taylor L (eds). Recent advances in surgery. Churchill Livingstone (1999) 21: 85-96.
- **Moss A A:** Imaging of colorectal carcinoma. Radiology 170: 308-314, 1989.
- **Moller T B and Reif E:** abdomen and pelvis. In Moller T B and Reif E (eds): pocket atlas of cross sectional anatomy: CT and MRI. Thieme volume 2. 90-230, 1994
- **Nelson R C, Chezmar J L, Sugarbaker P H, Bernardino M E:** Hepatic tumors: comparison of CT during arterial portography, Delayed CT, and MR imaging for preoperative evaluation. Radiology 172: 27-34, 1989.
- **Olson R M, Perencevich N P, Malcolm A W, Chaffey J T, and Wilson R E:** Patterns of recurrence following curative resection of adenocarcinoma of the colon and rectum. Cancer 45:2969-2974, 1980
- **Ott D J, Gelfand D W, Wu W C, Kerr R M:** Sensitivity of double contrast barium enema: emphasis on polyp detection. AJR 135: 237-330, 1980.

- *Ott D J, Gelfand D W, Wu W C, Albin D S.* Colon polyp morphology on double contrast barium enema: Its pathologic predictive value. *AJR*, 141: 965-970, 1983.
- *Ott D J, Chen Y M, Gelfand, D W, Wu W C, and Munitz H A:* Single contrast versus double contrast barium enema in the detection of colonic polyps *AJR* 146: 993-996, 1986.
- *Ott D J:* Role of the barium enema in colorectal carcinoma. *Radiologic Clinics of North America* 31: 1293:1313, 1993.
- *Pescatori M, Maria G, Beltrani B:* Site, emergency and duration or symptoms in the prognosis of colorectal cancer. *Dis Colon Rectum* 25:33-40, 1982
- *Potter J D, Slattery M L, Bostick R M, et al:* Colon cancer: A review of the epidemiology. *Epidemiol Rev* 15:499-545, 1993
- *Paulson E K, Baker M E, Hilleren D J, Jones W P, Knelson M H, Nadel S N, Leder R A, Meyers, W*

C: CT arterial portography: causes of technical failure and variable liver enhancement. *AJR* 159: 745-749, 1992.

- ***Reznek R H, White F E, Young J W, and Kelsey I:*** The appearances on computed tomography after abdomino-perineal resection for carcinoma of the rectum: A comparison between the normal appearances and those of recurrence. *Br J Radiol* 56:237-240, 1983.
- ***Rifkin M D, Ehrlich S M, Marks G:*** Staging of rectal carcinoma: Prospective comparison of endorectal US and CT. *Radiology* 170:319-322, 1989.
- ***Skucas J, Spataro R F, Cannucciari D P:*** The radiographic features of small colon cancers. *Radiology* 143: 335-340, 1982
- ***Smith C:*** Colorectal cancer: Radiologic diagnosis. *Radiologic Clinics of North America* 35: 439:456, 1997.
- ***Soyer P, Levesque M, Elias D:*** Preoperative assessment of resectability of hepatic metastasis from colonic carcinoma: CT portography Vs sonography and dynamic CT. *AJR* 156: 297-302, 1991.

- **Steele G D:** Follow-up plans after treatment of primary colon and *rectum cancer*. *World J Surg* 15:583-588, 1991
- **Steele G D and Mayer R J:** Adenocarcinoma of the colon and rectum. In Zuidema G D, Shackelford's Surgery of the alimentary tract. W C Saunders company third edition 11: 124, 1991.
- **Steele G D, Mayer R J:** Adenocarcinoma of the colon and rectum. In Haubrich W S, Schaffner F (eds): Bockus Gastro-enterology. Philadelphia/WB Saunders. 124-139,1995
- **Sugimura K, Carrington B M, Quivey J M, et al:** Post irradiation changes in the pelvis: Assessment with MR imaging. *Radiology* 175: 805-813, 1990.
- **Tabbarah H J:** Gastrointestinal tract cancers. In Casciato D A, Lowitz: Manual of clinical oncology, third edition, Little, Brown and company9: 145163, 1995.

- **Thompson W M, Halvorsen R A, Foster W L, Roberts L, and Gibbons R:** Preoperative and postoperative CT staging of rectosigmoid carcinoma. *Am J Roentgenol* 146:703- 710, 1986
- **Thompson W M and Trenkner S W:** Staging colorectal carcinoma. *Radiologic Clinics of North America* 32:25-37, 1994.
- **Trenkner S W and Thompson W M:** Imaging of the recurrent carcinoma of the gastrointestinal tract. *Radiologic Clinics of North America* 31: 1255-1264, 1993.
- **Thoeni R F, and Peters A:** Double contrast barium enema examination and endoscopy in the detection of polypoid lesions in the cecum and ascending colon. *Radiology* 144: 257-260, 1982.
- **Thoeni R F:** Colorectal cancer: Cross sectional imaging for staging of primary tumors and detection of local recurrence. *AJR* 156: 909-915, 1991.
- **Thoeni R F:** Colorectal cancer: Radiologic staging. *Radiologic Clinics of North America* 35: 457;487, 1997.

- **Thomas B:** The colon. In Sutton D, Whitehouse R W, Jenkins J P R, Davies E R, Murfitt J, and Lees W R: Textbook of radiology and imaging. Sixth edition Churchill Livingstone. Volume 2 31: 891-917, 1998.
- **Truong J D, Wagner J and Johnson C D:** Colorectal carcinoma: sonographic detection. AJR,170: 485-489, 1998.
- **Umpleby H C, and Williamson R C N:** Anastomotic recurrence of large bowel cancer. Br J Surg,74: 873-878, 1987.
- **Willett C G, Haller D and Steele G.** controversies in the management of localized rectal cancer. Proc Am Soc Clin Onco 212-220, 1999.
- **Wolmark N, Wieand H S, and Rokette H E:** The prognostic significance of tumor and location and bowel obstruction In Dukes B and C colorectal cancer. Ann surgery 198: 743-752, 1983.
- **Zerhouni E A, Hulnick D H, et al:** Air insufflation of the colon as an adjunct to computer tomography of the pelvis. J Comput Assist Tomogr 8:797- 800, 1984

- *Zerhouni E A, Rutter C, Hamilton S R et al.* CT and MR imaging in the staging of colorectal carcinoma: report of the radiology diagnostic oncology group II. *Radiology* 1996; 200:443-451.