

REFERENCES

- Abott, M.: Congenital cardiac disease, in Osler's Modern Medicine, Vol. 4. Philadelphia, Lea and Febiger, 1927.
- Abraham M. Rudolph: Congenital diseases of the heart, pp.225-229, 1976.
- Alpert, B.S.; Cooke, D.H.; Vorgnese, P.J. and Rowe, R.D.: Spontaneous closure of VSD. A ten year follow-up. Pediatrics 63: 204, 1979.
- Allen, H.D.; Goldberg, S.J.; Sahn, D.J.; Ovitt, T.W. and Goldberg, B.B.: Suprasternal notch echocardiography. Assessment of its clinical utility in pediatric cardiology. Circulation 55: 605, 1977.
- Allen, H.D.; Larter, W.; Goldberg, S.J.: The thick septum; echocardiographic differentiation of its causes (abstract). J. Clin. Ultrasound 2: 222, 1974.
- Arcilla, R.A.; Agustsson, M.H.; Bicoff, J.P.; Lynfield, J.; Weinberg, M., Jr.; Fell, E.H. and Casual, B.M.: Further observations the natural history of isolated VSD in infancy and childhood. Serial cardiac catheterization studies in 75 patients. Circulation 26: 560, 1963.
- Arey, L.B.: Developmental anatomy, 6th ed. Philadelphia, W.B. Saunders Co., 1959.
- Arey, L.B.: Developmental anatomy, 7th ed. Philadelphia, W.B. Saunders Co., 1965.
- Becu, L.M.; Fontana, R.S.; Dushane, J.W.; Kirklin, J.W.; Burchell, H.B. and Edwards, J.E.: Anatomic and pathologic studies in VSD. Circulation 14: 349-364, 1956.

- Bloom, K.R.; Rodrigues, L. and Swan, E.M.: Echocardiographic evaluation of left-to right shunt in ventricular septal defect and persistent ductus arteriosus. Br. Heart J. 39: 260, 1977.
- Bloomfield, D.K.: The natural history of VSD. Br. Heart J. 20: 97, 1958.
- Brotmacher, L. and Campbell, M.: The natural history of ventricular septal defects. Br. Heart J. 20: 97, 1958.
- Collins, G.; Calder, L.; Rose, V.; Kidd, L. and Keith, J.D.: VSD: Clinical and hemodynamic changes. Am. Heart J. 84: 695, 1972.
- Copenhaver, W.M.: Heart, blood vessels and entodermal derivatives. In B.H. Willier, P. Weiss and Hamburger (eds.). Analysis of Development. Prentice-Hall, Englewood Cliffs, N.J., 1955.
- Corone, P.; Doyon, F.; Gaudeau, S.; Guerin, F.; Vernant, P.; Ducam, H.; Rumeau-Rouquette, C. and Gaudeul, P.: Natural history of VSD. A study involving 790 cases. Circulation 55: 908, 1971.
- Corone, P.; Doyon, F.; Gaudeau, S.; Guerin, F.; Vernant, P.; Ducam, H.; Rouquette, C.R. and Gaudeul, P.: Natural history of VSD. Circulation 55: 908, 1977.
- Dammann, J.E., Jr.; Thompson, W.M., Jr.; Sosa, O. and Christ-Lic, B.I.: Embryology, physiology of some VSD. Amer. J. Cardiol., S., 136, 1968.
- Davis, C.L.: Development of the human heart from its first appearance to the stage found in embryos of twenty paired somites. Contrib. Embryol. Carnegie Inst. Wash. 19: 245-284, 1927.

- De Haan, R.L.: Morphogenesis of the vertebrate heart in organogenesis. R.L. De Haan and H. Cirsprung (ed.). New York, Holt, Rinehart and Winston, 1965.
- De Haan, R.L.: Organization of the cardiogenic plate in the early chick embryo. *Acta Embryol. Morph. Exp. (Palermo)* 6: 26-38, 1963.
- Deutsch, A.S.: VSD. A review. *Disc. Chest* 37: 98-110, 1960.
- Edwards, J.E.; Corey, L.S.; Neufeld, H.N. and Lester, R.G.: Congenital heart disease. Correlation of pathologic anatomy and angiocardiology. Philadelphia: W.B. Saunders Company, Vol. I and II, 1965.
- Edwards, J.E.: Congenital malformations of the heart. In S.E. Gould (ed.): *Pathology of the heart*, 2nd ed. Springfield, Ill., Charles, Thomas, 1960.
- Evans, J.R.; Rowe, R.D. and Keith, J.D.: Spontaneous closure of ventricular septal defects. *Circulation* 22: 1044, 1960.
- Freedom, R.M.; White, R.D.; Pieroni, D.R.; Vorghese, P.Z.; Krovetz, L.J. and Rowe, R.R.: The natural history of the so-called aneurysm of the ventricular septum. *Circulation* 49: 375, 1974.
- Friedman, W.F. and Pitlick, P.T.: VSD in infancy. University of California, San Diego (speciality conference). *West. J. Med.* 120: 295, 1974.
- Funabashi, T.; Yoshida, H.; Nakaya, S.; Maeda, T. and Taniguchi, N.: Echocardiographic visualization of ventricular septal defect in infants and assessment of hemodynamic status. Comparison of M-mode and two-dimensional imagings. *Circulation* Vol. 64 (5), pp. 1025-31, Nov., 1981.

- Glasser, S.R. and Eaucum, R.W., Jr.: Pulmonary valve fluttering in subpulmonic ventricular septal defect. *Am. Heart J.* 94: 3, 1977.
- Griffiths, S.P.; Blumenthal, S.; Jameson, A.G.; Ellis, K.; Morgan, B.C. and Malm, J.R.: Ventricular septal defect. Survival in adult life. *Am. J. Med.* 37: 28, 1964.
- Harrison, R.G.: A text book of human embryology, 2nd ed. Philadelphia, W.B. Saunders Co., 1963.
- Hibi, N. and Kambe, T.: Cross-sectional and M-mode echocardiographic study on ventricular septal defect. *JPN-Heart J.*, Vol. 20 (2), pp. 127-39, ISSN: 0021-4868, Mar., 1979.
- Hoffman, J.I.E. and Rudolph, A.M.: The natural history of ventricular septal defects. *Amer. J. Cardiol.* 16: 634, 1965.
- Keith, J.D.; Rose, V.; Collins, G. and Kidd, V.S.L.: VSD incidence, morbidity and mortality in various age groups. *Brit. Heart J.* 33-81, 1971.
- Keith, J.D.; Rowe, R.D. and Vlad, P.: Heart disease in infancy and childhood, New York, The Macmillan Company, 1967.
- Khtab: M.Sc., Cairo University: Evaluation of the diagnostic value of echocardiography and cardiac-catheterization in heart diseases in children, 1984.
- Kidd, L.; Roso, V.; Collins, G. and Keith, J.: The hemodynamics in VSD. *Amer. Heart J.* 70-732, 1956.
- Laird, W.P. and Fixler, D.E.: Echocardiographic characterization of shunting in children with VSD (abstract), *J. Clin. Ultrasound* 2: 240, 1974.

- Lavenne, F.; Typerghein, J.; Brasseur, L. and Meersseman, F.:
Complexe d'Eisenmenger. *Acta Cardiol. (Brux)* 9: 249-262,
1954.
- Lester, L.A.; Vitullo, D.; Sodt, P.; Hutchison, N. and Arcilla, P.:
An evaluation of the left atrial/aortic root ratio in
children with ventricular septal defect. *Circulation*
60: 364, 1979.
- Lev, M.: The pathologic anatomy of VSD. *Dis. Chest*, 35, 533, 1959.
- Lundstrom, N.R.: Clinical applications of echocardiography in
normal infants and children. *Acta Paediatr. Scand.* 63:
23, 1974.
- Mitchell, S.C.; Berendes, H.W. and Clark, W.M., Jr.: The normal
closure of interventricular foramen. *Amer. Heart J.* 73:
334-338, 1967.
- Mudd, J.G.; Aykent, Y.; Williams, V.L.; Hamlon, C.R. and Fagan, L.F.:
The natural history of 252 patients with proven ventricu-
lar septal defects. *Am. J. Med.* 39: 946, 1965.
- Nadas, A.S. and Fyler, P.: *Pediatric cardiology*. Philadelphia:
W.B. Saunders Company, 1973.
- Nadas, A.S.; Scott, L.P.; Houck, A.J. and Radolph, A.M.: Spontaneous
functional closing of VSD. *New Eng. J. Med.* 264: 3090
316, 1961.
- Neidman, W.H.; Blount, S.G., Jr.; Dushane, J.W.; Gersony, W.H.;
Hayes, C.J. and Nadas, A.S.: Clinical course in ventricu-
lar septal defects. Natural history study. *Circulation*
56 (Suppl.): 7-56, 1977.

Maadi Hospital
Cardiology Department

ECHOCARDIOGRAPHIC REPORT

Name of Patient :

Age :

Clinical Diagnosis:

Date :

Registration number:

Dimensions	Patient	Normal
Left Atrium	1.9-4.0	cm
Aortic Root	2.0-3.7	cm
Aortic Valve	1.6-2.6	cm
Right ventricle	0.7-2.3	cm
Left vent. Diastole	3.5-5.6	cm
Left vent. Systole		
Septal thickness	0.7-1.1	cm
L.V. Post. wall	0.7-1.1	cm

Mitral Valve

E - F slope m m/sec

Aortic valve

Pulmonary valve

Tricuspid valve

Septal Motion

Pericardial Effusion

Signature

Comment:

المساعد الفني

رقم التسجيل ————— الاسم

ونم الجناح ————— رقم الحجرة

التشخيص الإكلينيكي

رئيس القسم المحول منه المريض

التشخيص بعد القسطرة :

الطبيب الذي قام بعمل القسطرة -

التاريخ / / ١٩٧

[illegible]

min.

at

11.8.

رقم التسجيل الاسم
السن رقم الجناح
التشخيص الأكلينيكي
القسم المحول منه المريض

PROCEDURE

Co-operation of patient :

RESULTS

[illegible]

(مرفق رقم ٢٠٠٤)

مستشفى القوات المسلحة بالعادي

تقرير قسطرة القلب

Catheterization No. _____

رغم التسجيل _____ اسم المريض _____
رغم الجناح _____ رقم الحجرة _____ السن _____
التشخيص _____ التاريخ ١٩ / /



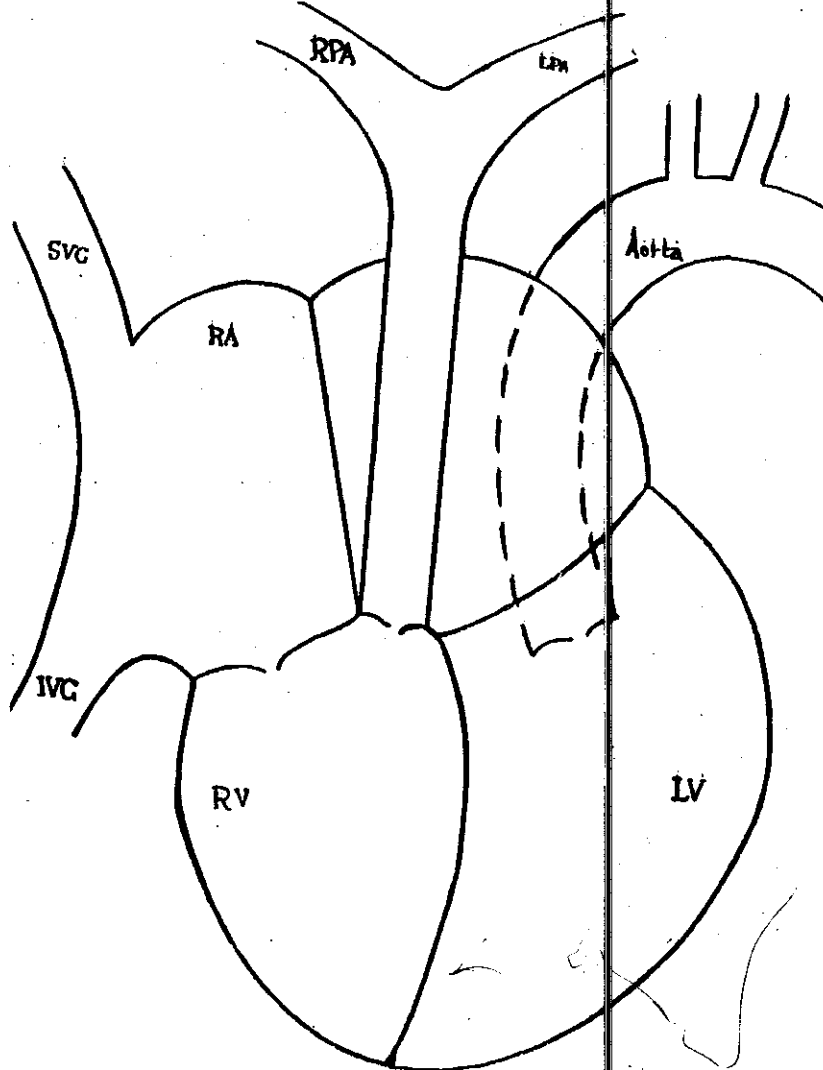

Hb GRMS.
Cap. VOLS%
CAL O₂ Consumption

BLOOD IN % SATURATION INDICATED 94
PRESSURES IN MM/HG. INDICATED (35/26)

(إدارة الطبقات والنشر ١٩٧١/١٩٧٢/٧٠٠٠)